Protocol: Diving Injury (Decompression Sickness or Bends)

PDN: 6235.01 Last Updated: April 2, 2003 Subject: Environmental Emergency Page 1



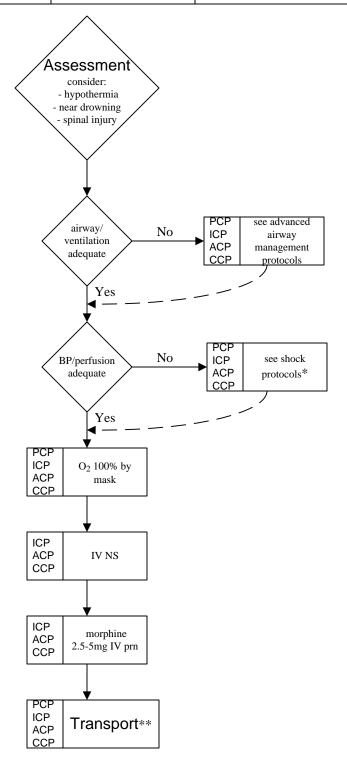

^{*}watch for tension pneumothorax

^{**}there is no need to transport in left lateral decubitus